

your orthopaedic connection

orthopaedic information you can trust

**AAOS**  
AMERICAN ACADEMY OF  
ORTHOPAEDIC SURGEONS

your orthopaedic connection

orthopaedic information you can trust

**AAOS**  
AMERICAN ACADEMY OF  
ORTHOPAEDIC SURGEONS

[Find an Orthopaedist](#)

[AAOS Home](#)

[Home](#)

[About Orthopaedics](#)

[Glossary of Orthopaedic Words](#)

[In the News](#)

Languages

[Español](#)

[Other Languages](#)

Parts of the Body

[Shoulder, Arm & Elbow](#)

[Hand & Wrist](#)

[Spine & Neck](#)

[Hip](#)

[Knee & Leg](#)

[Foot & Ankle](#)

Categories

[Diseases & Syndromes](#)

[Arthritis](#)

[Tumors](#)

[Other Diseases & Syndromes](#)

[Broken Bones & Injury](#)

[Treatment & Rehabilitation](#)

[Joint Replacement](#)

[Other Treatment & Rehabilitation](#)

[Sports & Exercise](#)

[Prevention & Safety](#)

Patient Groups

[Children](#)

[Seniors](#)

Your Healthcare

[Managing Your Health](#)

[Patient Resources](#)

[Patient Stories](#)

Related Topics

[Arthritis Overview](#)

Copyright 2007 American Academy of  
Orthopaedic Surgeons

Shoulder Separation

[Description](#)

[Mechanism of injury](#)

[Diagnosis](#)

[Treatment](#)

Description

A shoulder separation is not truly an injury to the shoulder joint. The injury actually involves the acromioclavicular joint (also called the AC joint). The AC joint is where the collarbone (clavicle) meets the highest point of the shoulder blade (acromion).



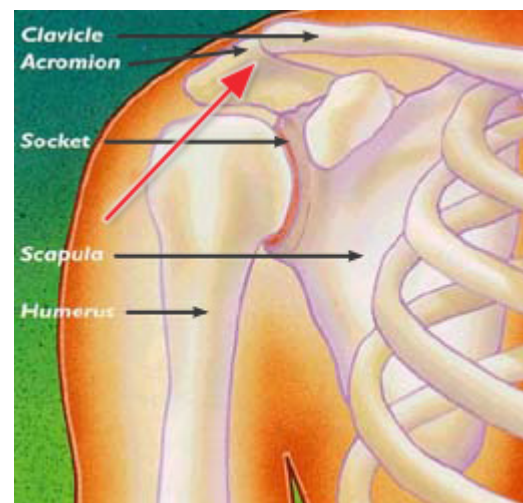

This figure shows the normal bony anatomy of the area. The red arrow points to the joint that comes apart in a shoulder separation injury.

[Top of page](#)

[Mechanism of injury](#)

## Arthritis Overview

(<http://orthoinfo.aaos.org/topic.cfm?topic=A00208>)

## [Common Shoulder Injuries](#)

Common Shoulder Injuries

(<http://orthoinfo.aaos.org/topic.cfm?topic=A00327>)

## [Shoulder Surgery](#)

Shoulder Surgery

(<http://orthoinfo.aaos.org/topic.cfm?topic=A00066>)

The most common cause for a separation of the AC joint is from a fall directly onto the shoulder. The fall injures the ligaments that surround and stabilize the AC joint.

If the force is severe enough, the ligaments attaching to the underside of the clavicle are torn. This causes the "separation" of the collarbone and wingbone. The wingbone actually moves downward from the weight of the arm. This creates a "bump" or bulge above the shoulder.



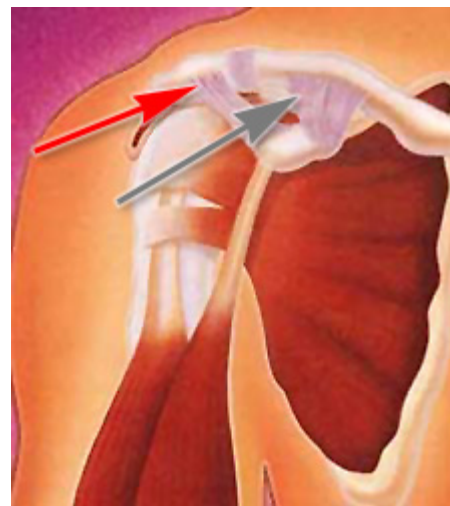

This figure shows the intact ligaments around the acromioclavicular joint. The red arrow points to the ligaments that are around the joint itself. The gray arrow points out the important stabilizing ligaments underneath the collarbone.

The injury can range from a little change in configuration with mild pain, to quite deforming and very painful. Good pain-free function often returns even with a lot of deformity. The greater the deformity, the longer it takes for pain-free function to return.

- A mild shoulder separation involves a sprain of the AC ligament that does not move the collarbone and looks normal on X-rays.
- A more serious injury tears the AC ligament and sprains or slightly tears the coracoclavicular (CC) ligament, putting the collarbone out of alignment to some extent.

- The most severe shoulder separation completely tears both the AC and CC ligaments and puts the AC joint noticeably out of position.

[Top of page](#)

### Diagnosis

The injury is easy to identify when it causes deformity. When there is less deformity, the location of pain and X-rays help the doctor make the diagnosis. Sometimes having the patient hold a weight in the hand can increase the deformity, which makes the injury more obvious on X-rays.

[Top of page](#)

### Treatment

#### **Nonsurgical Treatment**

Nonsurgical treatments, such as a sling, cold packs, and medications can often help manage the pain. Sometimes, a doctor may use more complicated supports to help lessen AC joint motion and lessen pain.

Most people return to near full function with this injury, even if there is a persistent, significant deformity. Some people have continued pain in the area of the AC joint, even with only a mild deformity. This may be due to:

- Abnormal contact between the bone ends when the joint is in motion
- Development of arthritis
- Injury to a disk-like piece of cushioning cartilage that is often found between the bone ends of this joint

It is often worthwhile to wait and see if reasonable function returns without surgical treatment.

#### **Surgical Treatment**

Surgery can be considered if pain persists or the deformity is severe. A surgeon

might recommend trimming back the end of the collarbone so that it does not rub against the acromion.

Where there is significant deformity, reconstructing the ligaments that attach to the underside of the collarbone is helpful. This type of surgery works well even if it is done long after the problem started.

Whether treated conservatively or with surgery, the shoulder will require rehabilitation to restore and rebuild motion, strength, and flexibility.

[Top of page](#)

Last reviewed: October 2007

AAOS does not endorse any treatments, procedures, products, or physicians referenced herein. This information is provided as an educational service and is not intended to serve as medical advice. Anyone seeking specific orthopaedic advice or assistance should consult his or her orthopaedic surgeon, or locate one in your area through the AAOS ["Find an Orthopaedist"](#) program on this website.

Copyright 2007 American Academy of Orthopaedic Surgeons

Related Topics

[Arthritis Overview](#)

Arthritis Overview

(<http://orthoinfo.aaos.org/topic.cfm?topic=A00208>)

[Common Shoulder Injuries](#)

Common Shoulder Injuries

(<http://orthoinfo.aaos.org/topic.cfm?topic=A00327>)

[Shoulder Surgery](#)

Shoulder Surgery

(<http://orthoinfo.aaos.org/topic.cfm?topic=A00066>)

**Your Orthopaedic Connection**

The American Academy of Orthopaedic Surgeons

6300 N. River Road

Rosemont, IL 60018

Phone: 847.823.7186

Email: [orthoinfo@aaos.org](mailto:orthoinfo@aaos.org)

[Editorial Board & Staff](#) | [Contributors](#) | [Online Agreements](#) | [Linking Policy](#) | [Advertising & Sponsorship](#) | [Privacy Policy](#) | [AAOS News Bureau](#)

Copyright ©1995-2011 by the American Academy of Orthopaedic Surgeons. All material on this website is protected by copyright.

All rights reserved. This website also contains material copyrighted by third parties.